

Journal of Pharmaceutical Research International

33(64B): 175-181, 2021; Article no.JPRI.79205

ISSN: 2456-9119

(Past name: British Journal of Pharmaceutical Research, Past ISSN: 2231-2919,

NLM ID: 101631759)

A Study on Branching Pattern of Branches of Middle Meningeal Artery Based on Meningeal Grooves Present in the Cranial Cavity in South Indian Dry Skulls

Sushmitha a and Dinesh Premavathy a#*

^a Saveetha Dental College and Hospitals, Saveetha Institute of Medical and Technical sciences, Saveetha University, Chennai, India.

Authors' contributions

This work was carried out in collaboration between both authors. Both authors read and approved the final manuscript.

Article Information

DOI: 10.9734/JPRI/2021/v33i64B35371

Open Peer Review History:

This journal follows the Advanced Open Peer Review policy. Identity of the Reviewers, Editor(s) and additional Reviewers, peer review comments, different versions of the manuscript, comments of the editors, etc are available here:

https://www.sdiarticle5.com/review-history/79205

Original Research Article

Received 20 October 2021 Accepted 25 December 2021 Published 30 December 2021

ABSTRACT

Aim: To study the branching pattern of branches of the middle meningeal artery based on meningeal grooves present in the cranial cavity.

Introduction: Middle meningeal artery is the major human dural artery. It is a neurologically very important artery for treatment and study of various neural health problems. Its origin and course can vary a lot in relation with embryological development. Complex sequences of MMA gives many opportunities for variant anatomy. It is clinically very important.

Materials and Methods: In this study we decided to investigate the anatomical organisation of the MMA, its branching pattern by taking south indian human dry skulls (N=30). It can be easily traced next to foramen spinosum. The statistical analysis was performed using the t-test calculator.

Results: Most of the skulls had its middle branch of MMA from the anterior branch. There were many variations observed in the branching pattern.

Conclusion: The branching pattern had many anatomical variations, which differed from one skull to another. The future scope of this study is to analyse skulls of people from different ethnical groups, observe the variations and trace the correlations.

Senior Lecturer;

^{*}Corresponding author: E-mail: dineshp.sdc@saveetha.com;

Keywords: Middle meningeal artery; variant anatomy; dry skull; neurological importance; foramen spinosum.

1. INTRODUCTION

The knowledge of the anatomical arrangements of the middle meningeal artery (MMA) is of great importance in surgery and radiology [1-4]. This artery and its branches have implications in the pathophysiology of migraine by theories suggesting neurogenic information or cranial vasodilation [5,6,7]. The detailed information of MMA like arising it from the maxillary artery, entry into the cranial cavity and its branches are very important in neurovascular surgeries [8,9]. It is very well known that MMA originates from mentioned maxillary artery as earlier. predominantly periosteal, irrigating bone and dura matter [10-15]. It enters the floor of middle cranial fossa through foramen spinosum, travels latterly through a middle fossa bony ridge and curves anteriorly over upper greater a wing of sphenoid where it divides into frontal and parietal branch [16,17]. Frontal branch is located in a Bonny tunnel and is susceptible to tearing during trauma and this can produce many neurological disorders [18,19]. The knowledge and awareness of these anatomic variations becomes important for surgeons to reduce risk of complication during surgical repair. The rupture of this artery at superolateral aspect of the skull i.e. at pterion leads to epidural haematoma [20,21]. Moreover the MMA plays some important role in treatment of many diseases and recurrent chronic subdural haematoma (CDSH) [22-25]. By reviewing the medical importance of MMA, the study aimed to study various anatomical alterations in its branching pattern.

2. MATERIALS AND METHODS

The present study analyzed 30 adult dry skulls from a private dental College in Chennai. Only skulls that had bony tunnels and grooves formed from the MMA on either side were used. The statistical analysis was performed using the t-test calculator.

2.1 Tracing of the MMA

The MMA was first traced by finding out the foramen spinosum. From the foramen spinosum the anterior and posterior division of the artery divides, close observation of the traces gives us the arisal branch of MMA either from anterior or posterior branch.

2.2 Statistical Analysis

The statistical analysis was performed using the t-test calculator. The comparison between the morphometric organization of the right and left MMA from each skull were performed using a paired t test. The P value of 0.05 or less was considered significant in all statistical tests performed at 95% confidence interval.

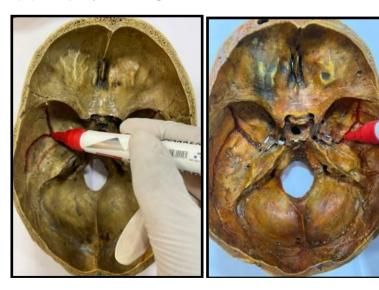

Fig. 1. Fig. 2.

Figs. 1 & 2. Shows the tracing procedure of the branching pattern of middle meningeal artery

3. RESULTS

The present study observed that by analysing the 30 skulls the branching pattern of each side was analysed and a table with the cumulative data is plotted below (Table 1). From this table the study inferred that the majority of middle branch of MMA has arisen from the anterior branch than the posterior one. In which Figs. 3, 4, 5 represent the exceptions or the rare anatomical variations among the 30 skulls analysed. Fig. 3 represents a dry skull with 2 posterior branches on each side and Fig. 4 represents a dry skull with a very larger artery size than the normal ones. Fig. 5 represents a dry skull which has two different branching patterns on either side of it. Fig. 6 represents a dry skull where the anterior branch has formed a bonny tunnel. A p value of 0.5 was obtained which shows there is no significance between the differences observed in the right and left sides for the 30 dry skulls.

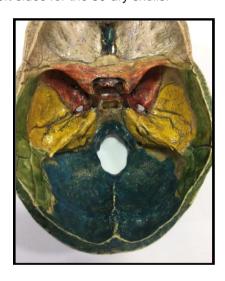

Fig. 3. Skull with 2 posterior branches

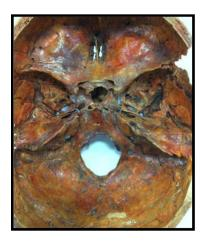

Fig. 4. Skull with large groove size

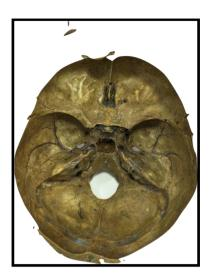

Fig. 5. Skull with different branching pattern on both sides a bony canal

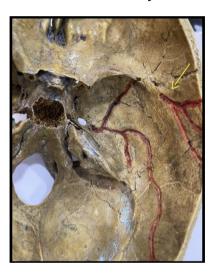

Fig. 6. Skull where the anterior branch forms

Table 1. Shows the number of the middle branches of MMA branching from anterior and posterior branches on each side

SIDE	ANTERIOR	POSTERIOR
RIGHT	19	11
LEFT	23	7

4. DISCUSSION

In the present study we investigated the branching pattern of MMA either from anterior or posterior branch, a similar study where morphological and histological features of the bony canal through which the MMA passes was examined. The study observed that the middle meningeal grooves were deepened and gradually enveloped the MMA. Interestingly a

study revealed histologically that the collagen tissues of the outer dural layer continued into the bony canal with the MMA [26]. Similar to the present study, morphometric analysis of the occurrence of bony canal and measuring the length of it including frontal and parietal branches in the skull were noticed [27].

One more study of the functional and morphological pattern of MMA, its embryological differences were done to observe variations [28].

artery which surrounds the middle meningeal artery is the auriculo temporal artery: it arises from a complex embryological origin which is the reason for many anatomical variations [29]. The importance of knowing about MMA is verv important in surgical revascularization in case of vascular injuries. MMA can be injured easily if it passes through the bony canal, its morphological and histological features were studied to improve surgical results [26].

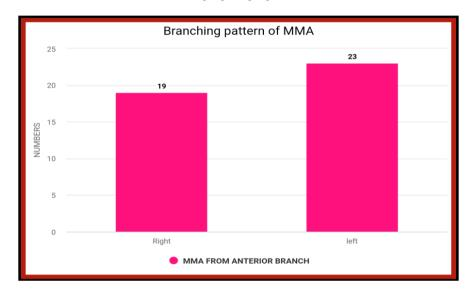

Graph 1. Shows the number of middle branches of MMA arising from the anterior branch on right and left sides. Y axis represents the number of skulls showing the mentioned pattern. X axis shows the respective sides whether left or right

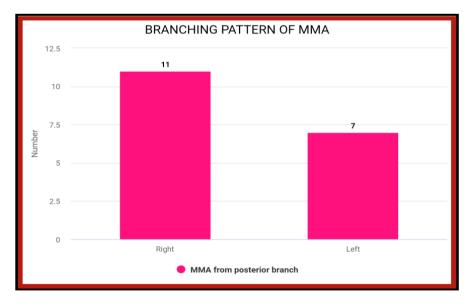

Graph 2. Shows the number of middle branches of MMA arising from the posterior branch on right and left sides. Y axis represents the number of skulls showing the mentioned pattern.X axis shows the respective sides whether left or right

(cSDH) Chronic subdural hematoma caused due to trauma which results in the injury of pterion which is right behind the temple, it is the thinnest part of the skull, where 4 types of bones come in contact. Underneath this lies the anterior region of MMA, thus it is often injured leading to cSDH [30]. This disease is said to be more common among the elderly people. MMA embolization offers the potential for a minimally invasive less morbid treatment in this age group [31]. The frontal branch of the MMA embedded in bony canal is omitted both in anatomical nomenclature, in this study we observed bony canal formation in few skulls out of the total similar to the study done by [32], where they studied the incidence and morphometry of the MMA bony canal and grooves on the skull base. In the present study we obtained the anatomical variations of the MMA. different branching patterns. However limitation of this present study should be acknowledged, first the age, race, gender etc of the 30 dry skulls is unknown, therefore correlation of the branching pattern with age, gender etc cannot be done. The future scope of this study is to collect dry skulls from different parts of the world, from people belonging to different ethnical groups and also analyse the correlation of the branching pattern with age, gender, descendants, etc.

5. CONCLUSION

The branching pattern of MMA in the skull shows variations in its branching and place where it branching, bony canal formation, etc. Further the study shows side differences in measuring the grooves. Thus the present concluded that studying branching patterns of MMA in the cranial cavity is an important parameter in anatomical studies, anthropometric studies, etc. and knowledge of it is off utmost importance and serves as a guiding tool in neurovascular surgeries.

CONSENT

It is not applicable.

ETHICAL APPROVAL

The study was approved by Institutional Review Board, Saveetha Dental College and Hospitals, Saveetha Institute of Medical and Technical Sciences.

COMPETING INTERESTS

Authors have declared that no competing interests exist.

REFERENCES

- 1. Sekar D, Lakshmanan G, Mani P, Biruntha M. Methylation-dependent circulating microRNA 510 in preeclampsia patients. Hypertens Res. 2019;42(10):1647–8.
- 2. Princeton B, Santhakumar P, Prathap L. Awareness on preventive measures taken by health care professionals attending COVID-19 patients among dental students. Eur J Dent. 2020;14(S 01):S105–9.
- Barma MD, Muthupandiyan I, Samuel SR, Amaechi BT. Inhibition of Streptococcus mutans, antioxidant property and cytotoxicity of novel nano-zinc oxide varnish. Arch Oral Biol. 2021;126:105132.
- Vijayashree Priyadharsini J. In silico validation of the non-antibiotic drugs acetaminophen and ibuprofen as antibacterial agents against red complex pathogens. J Periodontol. 2019;90(12): 1441–8.
- 5. Logeshwari R, Rama Parvathy L. Generating logistic chaotic sequence using geometric pattern to decompose and recombine the pixel values [Internet]. Multimedia Tools and Applications. 2020;79: 22375–88.
 - Available:http://dx.doi.org/10.1007/s11042-020-08957-9
- Priyadharsini JV, Vijayashree Priyadharsini J, Smiline Girija AS, Paramasivam A. In silico analysis of virulence genes in an emerging dental pathogen A. baumannii and related species [Internet]. Vol. 94, Archives of Oral Biology. 2018;93–8. Available:http://dx.doi.org/10.1016/j.archor albio.2018.07.001
- 7. Dian J, Linton J, Shankar JJ. Risk of recurrence of subdural hematoma after EMMA vs surgical drainage Systematic review and meta-analysis. Interv Neuroradiol. 2021;1591019921990962.
- Johnson J, Lakshmanan G, MB, RMV, Kalimuthu K, Sekar D. Computational identification of MiRNA-7110 from pulmonary arterial hypertension (PAH) ESTs: A new microRNA that links diabetes and PAH. Hypertens Res. 2020;43(4):360– 2.
- 9. Fiorella D, Hirsch JA, Arthur AS. Embolization of the middle meningeal

- artery for the treatment of chronic subdural hematoma: considerations for pragmatic trial design. J Neurointerv Surg [Internet]; 2021.
- Available:http://dx.doi.org/10.1136/neurints urg-2021-017458
- 10. Paramasivam A, Priyadharsini JV, Raghunandhakumar S, Elumalai P. A novel COVID-19 and its effects on cardiovascular disease. Hypertens Res. 2020;43(7):729–30.
- Pujari GRS, Subramanian V, Rao SR. Effects of celastrus paniculatus willd. and Sida cordifolia Linn. in kainic acid induced hippocampus damage in rats [Internet]. Indian Journal of Pharmaceutical Education and Research. 2019;53:537–44. Available:http://dx.doi.org/10.5530/ijper.53. 3.86
- 12. Rajkumar KV, Lakshmanan G, Sekar D. Identification of miR-802-5p and its involvement in type 2 diabetes mellitus. World J Diabetes. 2020;11(12):567–71.
- Uma Maheswari TN, Nivedhitha MS, Ramani P. Expression profile of salivary micro RNA-21 and 31 in oral potentially malignant disorders. Braz Oral Res. 2020;34:e002.
- 14. Gudipaneni RK, Alam MK, Patil SR, Karobari MI. Measurement of the maximum occlusal bite force and its relation to the caries spectrum of first permanent molars in early permanent Pediatr dentition. J Clin Dent. 2020;44(6):423-8.
- Chaturvedula BB, Muthukrishnan A, Bhuvaraghan A, Sandler J, Thiruvenkatachari B. Dens invaginatus: A review and orthodontic implications. Br Dent J. 2021;230(6):345–50.
- Ravisankar R, Jayaprakash P, Eswaran P, Mohanraj K, Vinitha G, Pichumani M. Synthesis, growth, optical and third-order nonlinear optical properties of glycine sodium nitrate single crystal for photonic device applications [Internet]. Vol. 31, Journal of Materials Science: Materials in Electronics. 2020;17320–31. Available:http://dx.doi.org/10.1007/s10854-020-04288-5
- 17. Wu S, Rajeshkumar S, Madasamy M, Mahendran V. Green synthesis of copper nanoparticles using Cissus vitiginea and its antioxidant and antibacterial activity against urinary tract infection pathogens [Internet]. Vol. 48, Artificial Cells,

- Nanomedicine, and Biotechnology. 2020; 1153–8.
- Available:http://dx.doi.org/10.1080/216914 01.2020.1817053
- Shotar E, Premat K, Lenck S, Degos V, Marijon P, Pouvelle A, et al. Angiographic anatomy of the middle meningeal artery in relation to chronic subdural hematoma embolization. Clin Neuroradiol [Internet]; 2021.
 - Available:http://dx.doi.org/10.1007/s00062-021-00996-5
- Vikneshan M, Saravanakumar R, Mangaiyarkarasi R, Rajeshkumar S, Samuel SR, Suganya M, et al. Algal biomass as a source for novel oral nanoantimicrobial agent. Saudi J Biol Sci. 2020;27(12):3753–8.
- 20. Alharbi KS, Fuloria NK, Fuloria S, Rahman SB, Al-Malki WH, Javed Shaikh MA, et al. Nuclear factor-kappa B and its role in inflammatory lung disease. Chem Biol Interact. 2021;345;109568.
- 21. Natali AL, Reddy V, Leo JT. Neuroanatomy, Middle Meningeal Arteries. In: StatPearls. Treasure Island (FL): StatPearls Publishing; 2020.
- 22. Okuma Y, Hirotsune N, Sotome Y, Kegoya Y, Matsuda Y, Sato Y, et al. Middle meningeal artery embolization for chronic subdural hematoma with cerebrospinal fluid hypovolemia: A report of 2 cases. Neurochirurgie [Internet]; 2021. Available:http://dx.doi.org/10.1016/j.neuchi.
 - Available:http://dx.doi.org/10.1016/j.neuchi. 2021.02.008
- 23. Rao SK, Kalai Priya A, Manjunath Kamath S, Karthick P, Renganathan B, Anuraj S, et al. Unequivocal evidence of enhanced room temperature sensing properties of clad modified Nd doped mullite Bi2Fe4O9 in fiber optic gas sensor [Internet]. Vol. 838, Journal of Alloys and Compounds. 2020:155603.
 - Available:http://dx.doi.org/10.1016/j.jallcom .2020.155603
- 24. Bhavikatti SK, Karobari MI, Zainuddin SLA, Marya A, Nadaf SJ, Sawant VJ, et al. Investigating the Antioxidant and Cytocompatibility of Linn Extract over Human Gingival Fibroblast Cells. Int J Environ Res Public Health [Internet]. 2021;18(13).
 - Available:http://dx.doi.org/10.3390/ijerph18 137162
- 25. Marya A, Karobari MI, Selvaraj S, Adil AH, Assiry AA, Rabaan AA, et al. Risk perception of SARS-CoV-2 infection and

- implementation of various protective measures by dentists across various countries. Int J Environ Res Public Health [Internet]. 2021;18(11). Available:http://dx.doi.org/10.3390/ijerph18
- Fujimoto M, Otsuka N, Ezure H, Moriyama H, Inoue Y, Mori R. Intracranial bony canal of the middle meningeal artery morphological and histological analysis. Okajimas Folia Anat Jpn. 2017;93(4):119– 25.

115848

- Honnegowda TM, Dineshan V, Kumar A. Morphometry of organization of middle meningeal artery through the analysis of bony canal in human's skull: A clinico-anatomical and embryological insight. J Craniovertebr Junction Spine. 2019;10(2):127–30.
- 28. Bonasia S, Smajda S, Ciccio G, Robert T. Middle Meningeal Artery: Anatomy and Variations. AJNR Am J Neuroradiol. 2020;41(10):1777–85.

- Kulkarni N. Middle meningeal artery [Internet]. Clinical Anatomy for Students: Problem Solving Approach. 2006;369–369. Available:http://dx.doi.org/10.5005/jp/books /10116 86
- 30. Moshayedi P, Liebeskind DS. Middle meningeal artery embolization in chronic subdural hematoma: Implications of pathophysiology in trial design. Front Neurol. 2020;11:923.
- 31. Joyce E, Bounajem MT, Scoville J, Thomas AJ, Ogilvy CS, Riina HA, et al. Middle meningeal artery embolization treatment of nonacute subdural hematomas in the elderly: A multiinstitutional experience of 151 cases. Neurosurg Focus. 2020;49(4):E5.
- 32. Eberlova L, Pisova S, Papezova L, Mirka H, Hosek P, Steflova M, et al. Bony canal and grooves of the middle meningeal artery: Mythic structures in anatomy and neurosurgery? Folia Morphol. 2020;79(3): 450–61.

© 2021 Sushmitha and Premavathy; This is an Open Access article distributed under the terms of the Creative Commons Attribution License (http://creativecommons.org/licenses/by/4.0), which permits unrestricted use, distribution, and reproduction in any medium, provided the original work is properly cited.

Peer-review history:
The peer review history for this paper can be accessed here:
https://www.sdiarticle5.com/review-history/79205